

Asian Journal of Medicine and Health

Volume 22, Issue 7, Page 108-114, 2024; Article no.AJMAH.118645 ISSN: 2456-8414

Spinal Adhesive Arachnoiditis Following Surgical Treatment for an Intramedullary Tuberculoma of the Conus Medullaris: A Case Report from Western Mexico

Luis Marquez-Bravo ^{a*}, Agustin Parra-Macias ^a, Natali Garcia-Cortes ^b and Joaquin Nuñez-Gomez ^a

^a Department of Radiology, Hospital general "Dr. Miguel Silva", Michoacan, Mexico.

^b Department of Pathology, Hospital general "Dr. Miguel Silva", Michoacan, Mexico.

Authors' contributions

This work was carried out in collaboration among all authors. All authors read and approved the final manuscript.

Article Information

DOI: https://doi.org/10.9734/ajmah/2024/v22i71051

Open Peer Review History:

This journal follows the Advanced Open Peer Review policy. Identity of the Reviewers, Editor(s) and additional Reviewers, peer review comments, different versions of the manuscript, comments of the editors, etc are available here: https://www.sdiarticle5.com/review-history/118645

Case Report

Received: 10/04/2024 Accepted: 15/06/2024 Published: 18/06/2024

ABSTRACT

Objectives: Describe a rare case of intramedullary tuberculoma (IMT) complicated by chronic adhesive arachnoiditis (CAA).

Presentation of Case: A 19-year-old woman presented with complaints of weight loss, progressive weakness of both lower limbs, and urinary retention. Neurological examination corroborated the motor dysfunction of the lower limbs, associated with sensory disturbances. Magnetic resonance imaging (MRI) detected a ring-enhancing intramedullary mass that expanded the conus medullaris.

^{*}Corresponding author: E-mail: luistemomarquez@gmail.com;

Cite as: Bravo , Luis Marquez-, Agustin Parra- Macias, Natali Garcia- Cortes, and Joaquin Nuñez- Gomez. 2024. "Spinal Adhesive Arachnoiditis Following Surgical Treatment for an Intramedullary Tuberculoma of the Conus Medullaris: A Case Report from Western Mexico". Asian Journal of Medicine and Health 22 (7):108-14. https://doi.org/10.9734/ajmah/2024/v22i71051.

A provisional diagnosis of neoplastic origin lesion was made and the patient received complete resection of the mass. Histopathology was consistent with tuberculoma. 8 months after beginning postoperative antituberculous therapy, neurological symptoms worsened and follow-up MRI showed a distorted spinal cord with arachnoid cysts and septations, findings that corresponded to CAA. Despite a new surgical intervention, the patient remained with lasting disability.

Discussion: IMT is an uncommon presentation of spine tuberculosis. The clinical manifestations mimic those of any space-occupying lesion (SOL), and are dependent on the location in the spine, thus a differential diagnosis with neoplastic, inflammatory, and other granulomatous lesions is required. Being IMT an encapsulated lesion, it is unexpected that the inflammatory response extends to pia-arachnoid layers conducting to complications, such as CAA. The association between IMT and CAA must be recognized, since it undermines the outcomes of therapeutical interventions.

Conclusion: The diagnosis of IMT complicated by CAA is challenging due to its low frequency. Therefore, this report emphasizes the importance of recognizing the clinical and radiological features of this association to allow an early diagnosis, and facilitate the selection of therapeutic interventions.

Keywords: Tuberculosis; intramedullary tuberculoma; magnetic resonance imaging; chronic adhesive arachnoiditis.

1. INTRODUCTION

Tuberculosis (TB) is a multifaceted disease secondary to infection by the bacillus Mycobacterium tuberculosis [1]. Central Nervous System Tuberculosis (CNS) TB is a distinct disease among other extrapulmonary variants of TB due to its significant morbidity and devastating complications Tuberculous [2]. meningitis, tuberculoma, miliary TB, tuberculous abscess, tuberculous encephalopathy, and spinal TB constitute the spectrum of CNS TB [3]. In the spine, arachnoiditis, spondylitis, and myelitis represent the vast majority of cases; however, there are rare presentations such as tuberculoma [3,4].

1.1 Intramedullary Tuberculoma

Tuberculomas are well defined focal masses that result from TB infection. In the spine tuberculomas may be extradural, intradural extramedullary or intramedullary in location [3,4]. To the date about 175 cases of intramedullary tuberculoma (IMT) have been reported in the literature [5,6,7,8,9]. Given low its frequency, prompt recognition of its clinical and radiological features, in which magnetic resonance imaging (MRI) plays an important role, is of vital importance for the selection of therapeutic interventions and avoid complications [10].

1.2 Chronic Adhesive Arachnoiditis

TB is the most common cause of infectious spinal arachnoiditis [11]. Chronic adhesive

arachnoiditis (CAA) is a devastating form of persistent pia-arachnoid inflammation that favors the formation of fibrinous exudates on the surface of nerve roots and spinal cord, which, in association with fibroblast proliferation and collagen deposition, lead to intrathecal scars and dural adhesions that affect cerebrospinal fluid (CSF) flow. This scar forming disease has a highly variable clinical presentation and may progress to an incapacitating condition [12].

In this report, we summarize an unusual case of IMT affecting the conus medullaris that progressed to CAA, despite medical treatment.

2. CASE PRESENTATION

A 19-year-old mestizo woman from western Mexico with no family history of tuberculosis or immunosuppression was admitted complaining of weight loss, sensory disturbances of the left lower limb, and progressive weakness of both lower limbs for the past 6 months. 1 week before admission, persistent back pain and a feeling of incomplete urine voiding added. On examination, cognitive functions and cranial nerves were normal. Muscle strength in the right lower extremity was 4/5 and in the left lower extremity was 3/5. Hypoesthesia was found in areas below the T8 dermatome, her reflexes were brisk and a rest tremor was found in the right lower extremity. Laboratory tests were hemoglobin of 10 g/dL, white blood cells of 6,700/mcL, platelets of 397,000 cells/mcL, serum creatinine of 0.7 mg/dL, blood urea nitrogen of 23.1 mg/dL, and glucose of 70 mg/dL. Hypochromic, microcytic anemia was treated with oral iron supplementation. The patient tested negative for HIV. Plain X-rays of the chest and dorsolumbar spine were normal. Magnetic resonance imaging of the brain and entire spine revealed an intramedullary mass at the T12-L1 level, causing a fusiform enlargement of the conus medullaris (Fig. 1). The oval-shaped mass measured $1.4 \times 1 \times 0.9$ cm, had sharp margins, and showed a central isointense signal to the cord with a hyperintense halo in the T1 weighted images (WI) and heterogeneous intensity, mainly hypointense in T2 WI, surrounded by cord edema spanning from T6 to L1. On the postgadolinium T1 sequence, the mass exhibited an avid ring-enhancement pattern. Since this mass behaved as a space-occupying lesion (SOL), a provisional diagnosis of glioma or ependymoma was given and resection surgery was offered to the patient.

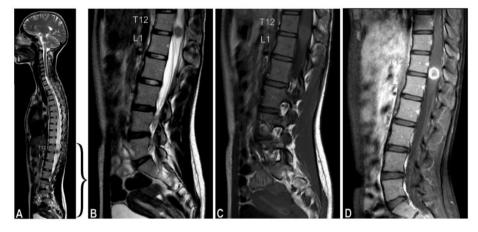

Fig. 1. (A) Neuroaxis magnetic resonance imaging and (B) sagittal T2 weighted image of the thoracolumbar spine showing a hypointense intramedullary lesion at the T12-L1 level associated with cord edema spanning from T6-L1. (C) In the sagittal T1 weighted image a fusiform dilation of the conus medullaris is seen. (D) Gadolinium-enhanced T1 weighted image that reveals a ring enhancing pattern of the lesion

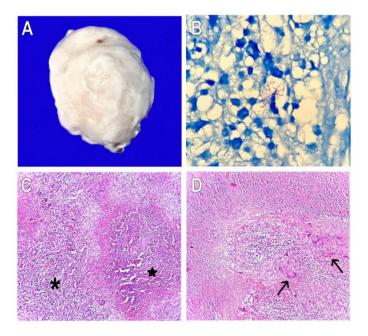

Fig. 2. (A) Photograph of the pathologic specimen obtained by laminectomy showing a whitish and rounded soft tumor. (B) Photomicrograph highlighting acid-alcoholic resistant bacilli at Ziehl-Neelsen stain (100 x). (C-D) Photomicrographs of hematoxylin and eosin staining showing granulomatous lesions with central caseating necrosis (star) surrounded by epithelioid cells, lymphocytes (asterisk) and peripheral giant Langhans giant cells (arrows)

Marquez-Bravo et al.; Asian J. Med. Health, vol. 22, no. 7, pp. 108-114, 2024; Article no.AJMAH.118645

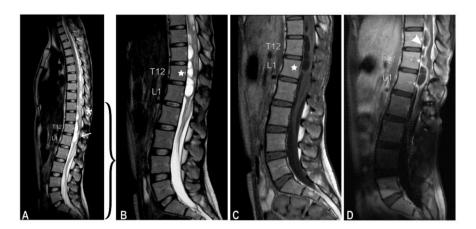

Fig. 3. Follow-up magnetic resonance imaging. (A) Weighted sagittal T2 image of the thoracolumbar spine showing a distorted cord, with edema, and alternating segments of the tethered cord (asterisk) and atrophy (arrow) extending from T6 to L1. (B-C) Sagittal images weighted T2 and T1 focused on the low thoracic and lumbar spine exhibiting a loculated arachnoid cyst with a mass effect on the cord, delimited by arachnoid septations (star). (D) T1 weighted gadolinium-enhanced image revealing pial and dural enhancement (arrow head).

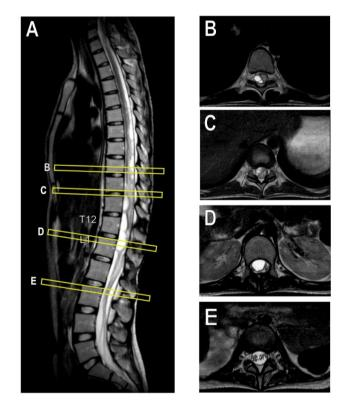

Fig. 4. Follow-up magnetic resonance imaging. (A) Weighted sagittal T2 image of the thoracolumbar spine showing axial sections at different levels (yellow rectangles). (B-C) Axial T2 weighted images showing loculated arachnoid cyst with a tethered cord, (D) cord atrophy, and (E) cauda equina nerve fibers forming a soft tissue mass at both margins of the thecal sac

The excision of the lesion was made by posterior approach through laminectomy from the level T11 to L2. The midline durotomy exposed a soft, whitish, avascular, multilobulated, soft tumor, reaching the pial surface and infiltrating the dorsal nerve roots, thereby dissected the tumor using microsurgical technique. Histopathological examination showed chronic granulomatous inflammatory changes characterized bv granulomas composed of central caseating necrosis surrounded by peripheral multinucleated Langhan's-type giant cells, epithelioid cells and lymphocytes. Ziehl-Neelsen staining identified M. tuberculosis (Fig. 2). These findings were consistent with IMT, and therefore the patient started antituberculous pharmacotherapy (APh). However, 8 months after surgery and APh, the weakness of both lower extremities and sensory worsened. disturbances leading to the confinement of the patient to bed. She was readmitted and a follow-up MRI at this point showed a distorted and tethered spinal cord secondary to cord atrophy alternating with cord edema, loculated arachnoid cysts with mass effect on the cord, and arachnoid septations, extending from T6 to L1 levels. At the bottom level of L2, the nerve roots were clumps that formed a soft tissue mass. After gadolinium, pial and dural enhancement was observed (Fig.3-Fig. 4). The previous findings corresponded to CAA and a new surgical intervention with cyst drainage and adhesion microlysis was Despite these procedures, the performed. strength of the lower extremities was not recovered.

3. DISCUSSION

IMT was first described by Abercrombie in 1828, occurs in 2 out of 1000 cases of TB of CNS and the intracranial tuberculoma to IMT ratio is approximately 42: 1 [5,13]. As in our case, the highest incidence of IMT is found in young people (mean age: 29.7 years) and has been attributed to the reactivation of a previous TB immunodeficiency infection by disorders. although our patient has neither a history of TB nor evidence of immunosuppression [10,14]. The clinical presentation differs according to the location of the injury, but motor weakness (100%) and sensory involvement (50%) are frequently described [10]. The bilateral weakness of the lower extremities associated with back pain, paresthesia and urinary dysfunction allowed us to suspect a conus medullaris syndrome, thus establishing the location of the disease in the spine [15]. Miyamoto et al. [16] reviewed 15 cases of IMT and found that the cervical and thoracic cord were the preferred segments affected with 47% of the cases each and the remaining 6 % corresponded to IMT of the conus. These frequencies have been proposed to be determined by the distribution of blood flow in the spinal cord, with the thoracic segment

receiving 45% of the entire supply of the cord [17].

The clinical presentations of IMT are indistinct from any other SOL; therefore, MRI is the optimal method to characterize intramedullary lesions [6]. The IMT shows a varying appearance according to each stage of the formation of granulomatous lesion. In the early phase, a noncaseating tuberculoma corresponds to a solid lesion. Subsequently, a central necrosis caseating zone surrounded by an external collagenous tissue capsule forms a solid caseating tuberculoma, which behaves isointense at T1WI and isointense to hypointense at T2WI. At contrastenhanced imaging a ring enhancement with hypointense center that gradually becomes hyperintense, as the caseation progresses, gives the appearance of the target sign. The imaging findings and histological examination of our patient were consistent with this last phase. In the last stage, a tuberculoma with central liquefaction is formed and mav be indistinguishable from an infectious abscess [10,18]. This variability in the appearance of the magnetic resonance may mimic neoplastic, inflammatory, demyelinating, vascular, and other granulomatous lesions. In addition to unusual imaging findings, the absence of previous or concurrent TB infection in a young adult without comorbidities led to doubt in diagnosis [10,18]. Surgical treatment was indicated due to suspicion of a neoplastic SOL, the size of the lesion, and the rapid onset of neurological dysfunction. Once IMT diagnosis was confirmed, we initiated APh, expecting an increase in its effectiveness, after removal of necrotic content and debulking of the tuberculoma [13,16].

To the best of our knowledge, this is the first report that relates CAA to IMT. The uncommon relationship between CAA and IMT can be explained by the tuberculoma structure itself, which is surrounded by a collagenous capsule and nervous tissue, characteristics that make extension to the meningeal layers difficult. The etiology of CAA is heterogeneous, with trauma, previous spinal surgery, infections, and epidural anesthetics among the main causes. Therefore, we believe that the surgical intervention synergized TB infection to develop CAA [11]. Magnetic resonance imaging is the gold standard for the diagnosis of CAA, having 92% sensitivity and 100% specificity [12,19]. In the follow-up MRI of our case, we found the most frequent to CAA affecting findings related the thoracolumbar spine, such as cord atrophy and tethering, cord edema, loculated arachnoid cvst. arachnoid septations. and pial-dural enhancement [19]. The distribution of cauda equina nerve fibers was described as forming a soft tissue mass at both margins of the thecal sac, thus corresponding to the most advanced stage of the disease or group 3 proposed by Delamarter et al. [20]. Despite the vast descriptions of the imaging features of CAA, many studies suggest that MRI and clinical findings are not related: therefore, clinicians should make decisions based on clinical data [21]. The progressive behavior of motor and sensory symptoms in our patient prompted the choice of surgical intervention to release cicatricial adhesions and recover CSF flow. However, as many other severe cases, our case was refractory to surgery and remained with lasting disability.

4. CONCLUSION

In this report, we presented a unique case of two uncommon clinical and radiological presentations of CNS TB. As patients with IMT may show only unspecific signs of an SOL, MRI is essential to discern the etiology among the more frequent intramedullary lesions. Recognition of imaging characteristics allows one reach an early diagnosis, easing the selection of therapeutic interventions that may yield a better result and avoid complications. CAA is an unexpected complication after surgical removal of IMT with a complex and not entirely understood pathophysiology. Therefore, future studies are required to improve the diagnosis and management of this devastating disease.

CONSENT

All authors declare that written informed consent was obtained from the patient for the publication of this case report and the accompanying images.

ETHICAL APPROVAL

As per international standards or university standards, written ethical approval has been collected and preserved by the author (s).

DISCLAIMER (ARTIFICIAL INTELLIGENCE)

We hereby declare that NO generative AI technologies such as Large Language Models (ChatGPT, COPILOT, etc) and text-to-image

generators have been used during writing or editing this manuscript.

COMPETING INTERESTS

Authors have declared that no competing interests exist.

REFERENCES

- Anonymous. Global tuberculosis report. World Health Organization; 2023. Accessed. 30 April 2024. Available:https://www.who.int/teams/global -tuberculosis-programme/tb-reports/globaltuberculosis-report-2023.
- Navarro-Flores A, Fernandez-Chinguel JE, Pachecho-Barrios Niels, Soriano-Moreno DR, Pacheco-Barrios K. Global morbidity and mortality of central nervous system tuberculosis: A systematic review and meta-analysis. J Neurol. 2022;269(7): 3482–94.
- Chaudhary V, Bano S, Garga UC. Central nervous system tuberculosis: an imaging perspective. Can Assoc Radiol J. 2017; 2(68):161–70.
- Nussbaum ES, Rockswold GL, Bermang TA, Erickson DL, Seljeskog EL. Spinal tuberculosis a diagnostic and management challenge. J Neurosurg. 1995;83:243–7.
- Alfin J, Akpa P, Shilong D, Bot G, Nwibo O, Kyesmen N, et al. Intramedullary tuberculoma of the conus medularis in an immunocompetent young adult with no pulmonary tuberculosis, the challenges of diagnosis and management: A case report and review of literature. Journal of West African College of Surgeons. 2023;13(2): 113–7.
- Adamu SM, Wudil AM, Alhassan AJ, Salihu MN, Koki YA, Adamu S, Musa AM, Abdullahi SA, Usaini BR, Muhammad IU, Ibrahim A. Prevalence of kidney dysfunction among orthopaedic patients in Northwestern Nigeria. Journal of Advances in Medicine and Medical Research. 2017;22(4):1-10. Available:https://doi.org/10.9734/JAMMR/2 017/31640.
- Lendoye W, Oukessou Y, Radhi H, Abada R, Mahtar M. Papillary microcarcinoma of thyroid with tuberculosis: An exceptional association. Asian Journal of Case Reports in Surgery. 2023;6(2):351-55.

Available:https://journalajcrs.com/index.ph p/AJCRS/article/view/432.

- Muthukumar N, Venkatesh G, Senthilbabu S, Rajbaskar R. Surgery for intramedullary tuberculoma of the spinal cord: report of 2 cases. Surgical neurology. 2006 Jul 1; 66(1):69-74.
- Sharma MC, Arora R, Deol PS, Mahapatra AK, Sinha AK, Sarkar C. Intramedullary tuberculoma of the spinal cord: a series of 10 cases. Clinical neurology and neurosurgery. 2002 Sep 1;104(4):279-84.
- 10. Parmar H, Shah J, Patkar D, Varma R. Intramedullary tuberculomas MR findings in seven patients. Acta radiol. 2000;41: 572–7.
- Sharma A, Goyal M, Mishra NK, Gupta V, Gaikwad SB. MR imaging of tubercular spinal arachnoiditis. AJR Am J Roentgenol. 1997;168:807–12.
- Anderson TL, Morris JM, Wald JT, Kotsenas AL. Imaging appearance of advanced chronic adhesive arachnoiditis: A retrospective review. AJR Am J Roentgenol; 2017;209:648–55.
- Muthukumar N, Venkatesh G, Senthilbabu S, Rajbaskar R. Surgery for intramedullary tuberculoma of the spinal cord: report of 2 cases. Surg Neurol. 2006;66(1):69–74.
- Sharma MC, Arora R, Deol PS, Mahapatra AK, Sinha AK, Sarkar C. Intramedullary tuberculoma of the spinal cord: a series of 10 cases. Clinical Neurology and Neurosurgery. 2002;104:279–84.

- 15. Harrop JS, Hunt Jr GE, Vaccaro AR. Conus medullaris and cauda equina syndrome as a result of traumatic injuries: management principles. Neurosurg Focus. 2004;16(6)e4:19–24.
- Miyamoto J, Sasajima H, Owada K, Odake G, Mineura K. Spinal Intramedullary Tuberculoma Requiring Surgical Treatment-Case Report. Neurol Med Chir (Tokyo). 2003;43:567–71.
- Garg D, Radhakrishnan DM, Agrawal U, Vanjare HA, Gandham EJ, Manesh A. Tuberculosis of the Spinal Cord. Ann Indian Acad Neurol. 2023;26(2):112– 126.
- Biakto KT, Arifin J, Wonggokusuma G, Micelli C. Tuberculoma of spine mimicking intramedullary tumour: A case report. Int J Surg Case Rep. 2020;76:231–6.
- Jurga S, Szymańska-Adamcewicz O, Wierzchołowski W, Pilchowska-Ujma E, Urbaniak Ł. Spinal adhesive arachnoiditis: three case reports and review of literature. Acta Neurol Belg. 2021;121:47–53.
- Delamarter RB, Ross JS, Masaryk TJ, Modic MT, Bohlman HH. Diagnosis of lumbar arachnoiditis by magnetic resonance imaging. Spine. 1990; 15(4):304–10.
- Parenti V, Huda F, Richardson PK, Brown D, Aulakh M, Taheri MR. Lumbar arachnoiditis: Does imaging associate with clinical features? Clin Neurol Neurosurg. 2020;192:105717 1–7.

© Copyright (2024): Author(s). The licensee is the journal publisher. This is an Open Access article distributed under the terms of the Creative Commons Attribution License (http://creativecommons.org/licenses/by/4.0), which permits unrestricted use, distribution, and reproduction in any medium, provided the original work is properly cited.

Peer-review history: The peer review history for this paper can be accessed here: https://www.sdiarticle5.com/review-history/118645